**FIG 1**



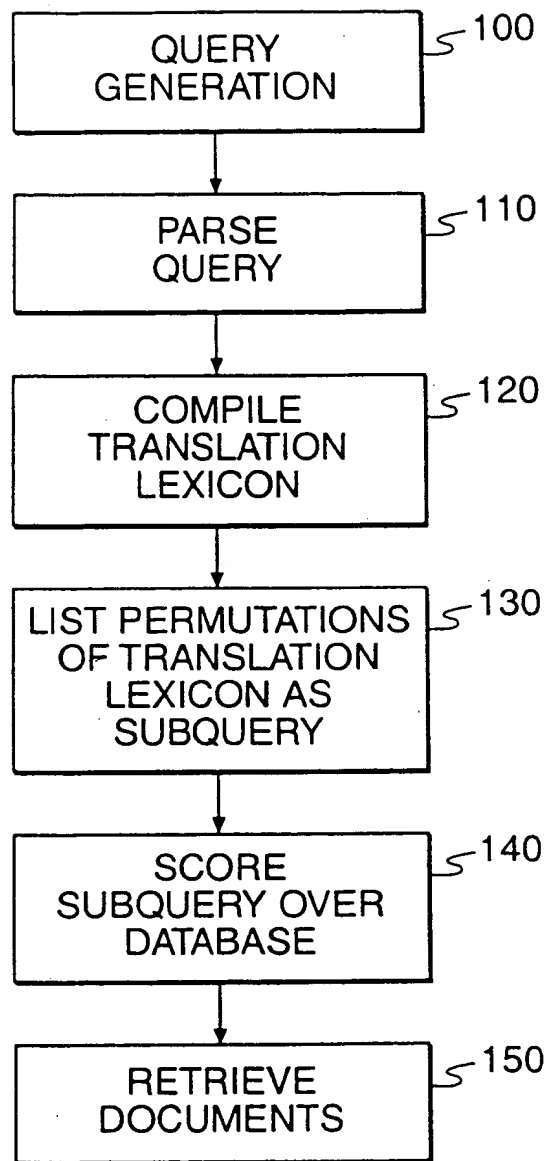

**FIG 2**

\\*

# 1

\#

BW REPORT #22:

\#

\!

-1 (PA VIEW) ( ) T

-1 (IS) ( ) V

-1 (COMPARED) ( ) V

-1 (TO) ( ) P

-1 (PREVIOUS EXAMINATION) ( ) T

-1 (DATED) ( ) V

-1 (10 22 91) ( ) X

\\$

-1 (SURGICAL CLIP) ( ) T

-1 (ARE) ( ) V

-1 (AGAIN) ( ) A

-1 (SEEN) ( ) V

-1 (ALONG) ( ) P

-1 (RIGHT MEDIASTINUM) ( ) T

-1 (AND) ( ) C

-1 (RIGHT HILAR REGION) ( ) T

\\$

-1 (ARE) ( ) V

-1 (NEW SURGICAL CLIP) ( ) T

-1 (IN) ( ) P

-1 (DISTRIBUTION) ( ) T

-1 (OF) ( ) P

-1 (CIRCUMFLEX ARTERY) ( ) T

-1 (AS WELL AS) ( ) C

-1 (4 INTACT STERNOTOMY WIRE) ( ) T

\\$

-1 (IS) ( ) V

-1 (PERSISTENT INCREASED RIGHT PARAMEDIASTINAL OPACITY) ( ) T

-1 (POSSIBLY) ( ) A

-1 (RELATED) ( ) V

-1 (TO) ( ) P

-1 (PREVIOUS RADIATION THERAPY) ( ) T

\\$

-1 (NEW PLATE LIKE OPACITY) ( ) T

-1 (ARE) ( ) V

-1 (SEEN) ( ) V

**FIG 3**

2025-09-09 09:00



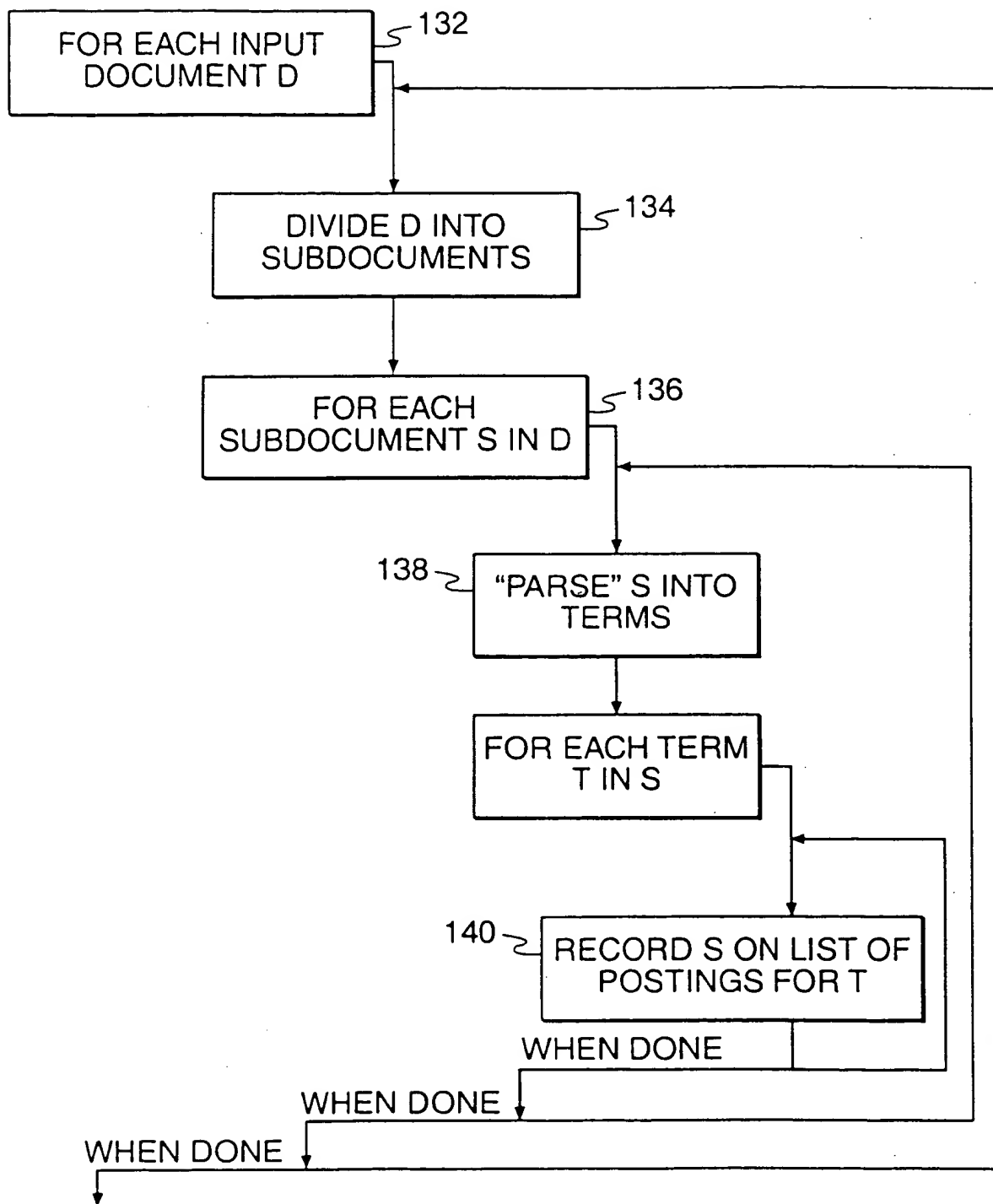

**FIG 4**

CONFIDENTIAL

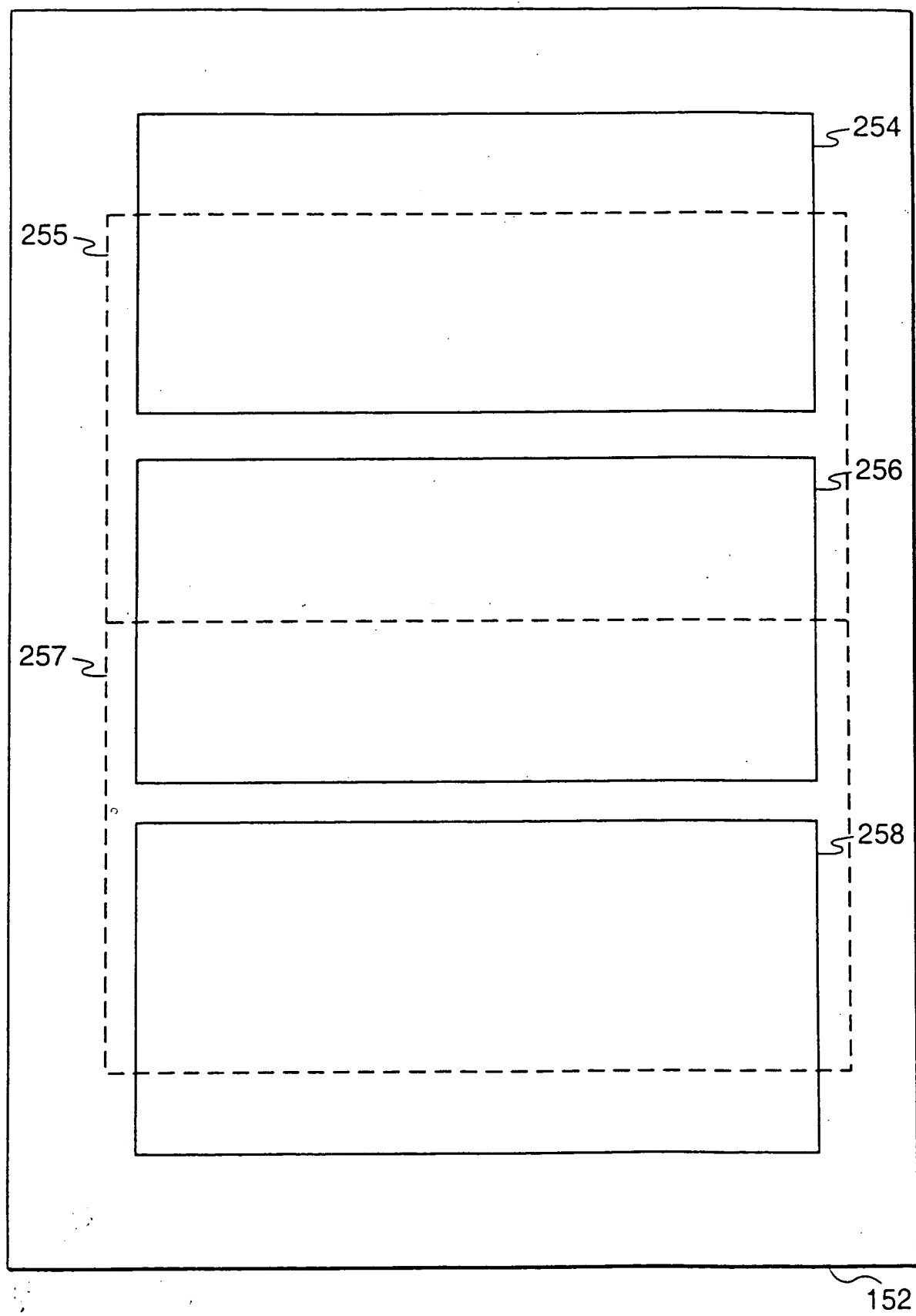

**FIG 5**

2025-09-09 09:00:00



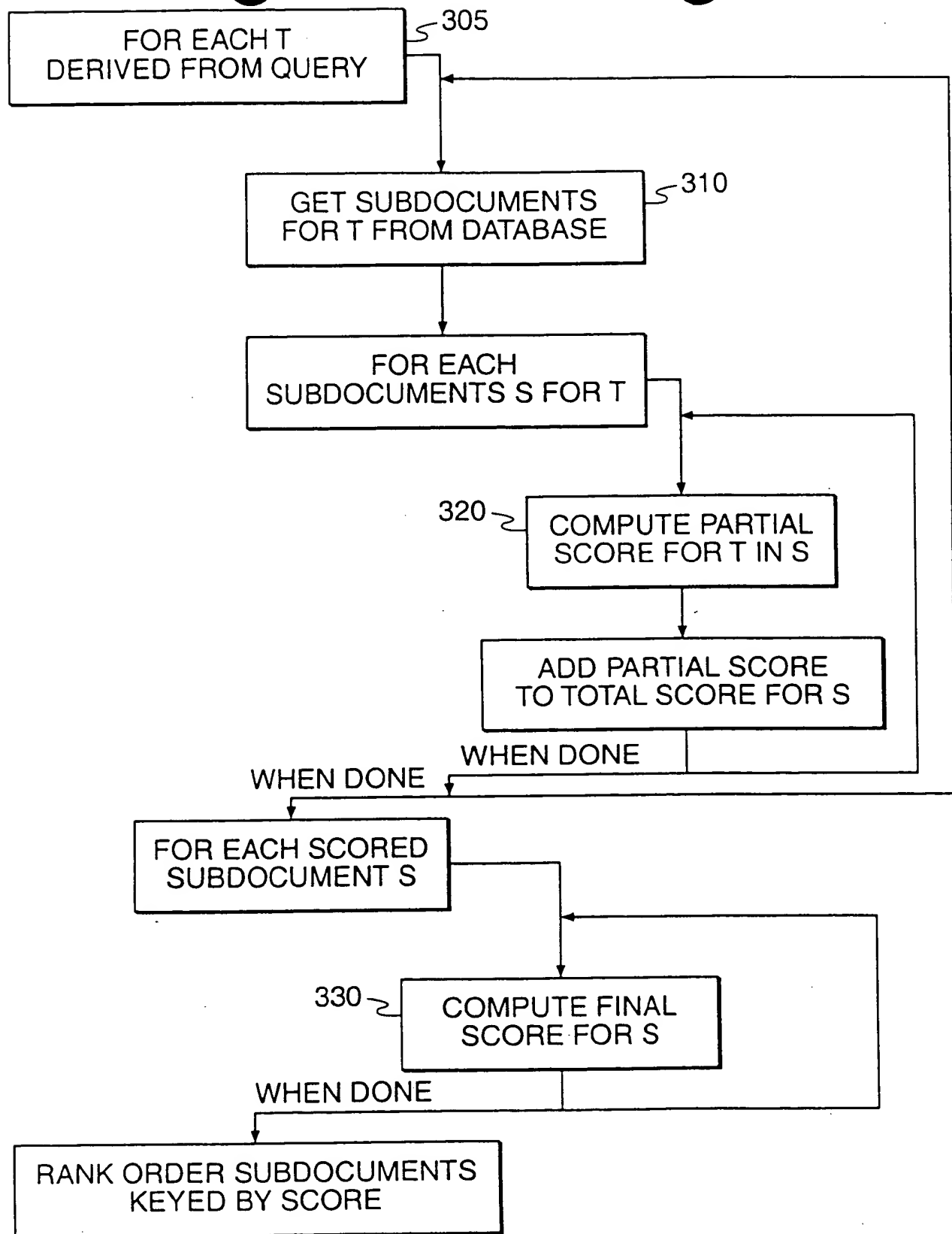

**FIG 6**



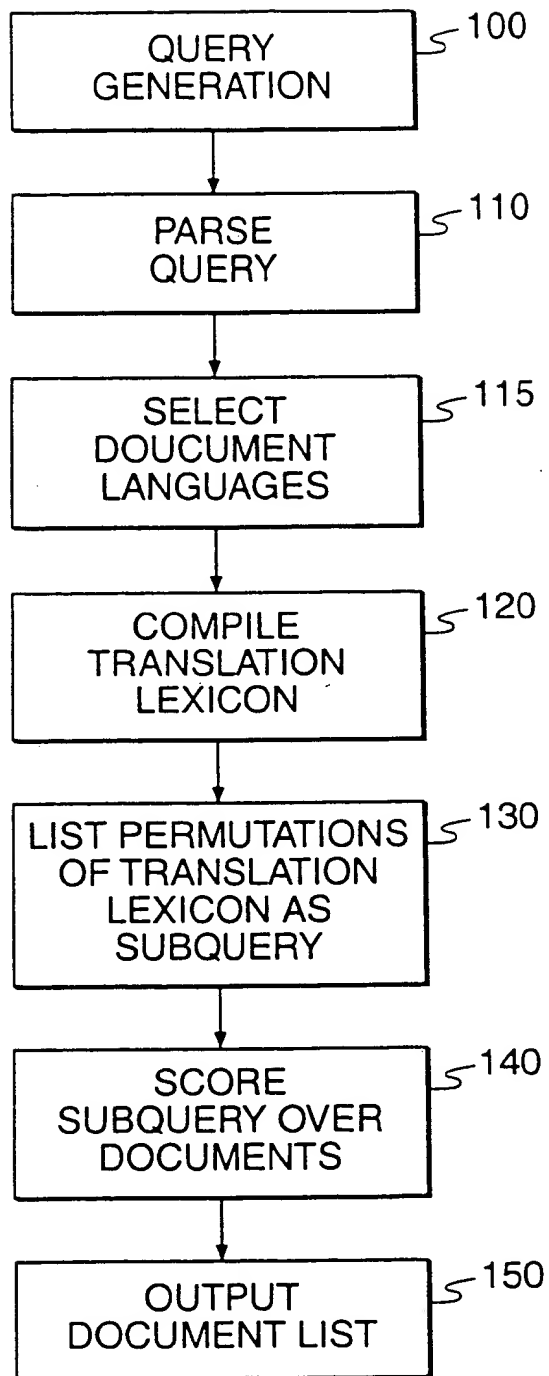

**FIG 7**